BALKAN MEDICAL JOURNAL THE OFFICIAL JOURNAL OF TRAKYA UNIVERSITY FACULTY OF MEDICINE

Balkan Med J 2013; 30: 253-4 • DOI: 10.5152/balkanmedj.2012.109

Case Report

Pityriasis Rosea Associated with Pegylated Interferon Alfa and Ribavirin Treatment in a Patient with Chronic Hepatitis C

Rahmet Güner¹, Şiran Keske², İmran Hasanoğlu³, Mehmet Taşyaran¹

- ¹Department of Infectious Diseases and Clinical Microbiology, Yıldırım Beyazıt University Faculty of Medicine, Ankara, Turkey
- ²Department of Infectious Diseases and Clinical Microbiology, Polatlı Duatepe State Hospital, Ankara, Turkey
- ³Department of Infectious Diseases and Clinical Microbiology, Atatürk Education and Research Hospital, Ankara, Turkey

ABSTRACT

Background: Pityriasis rosea is an acute inflamatory skin disease that the etiology is unknown but some viral agents like human herpes virus-6 and 7 and drugs are suspected.

Case report: A-58-year-old man with chronic hepatitis C was being followed up in our hospital. Pegylated interferon (PEG-IFN) alfa-2b (100 µg per week) and ribavirin (1000 mg/day) was started. In the third month of this treatment, the patient was diagnosed with pityriasis rosea (PR), which was confirmed by skin biopsy. PEG-IFN alfa-2b treatment for chronic hepatitis C was maintained and no therapy was given for PR. The lesions spontaneously improved within 5 weeks.

Conclusion: Interferon and ribavirin have several cutaneous side effects. Our case is the first case of PR, emerged in a patient with chronic hepatitis C while receiving PEG-IFN alfa 2b and ribavirin.

Key Words: Pityriasis rosea, chronic hepatitis C, ribavirin, pegylated interferon alfa-2b

Introduction

Interferon (IFN) alfa is used in combination with ribavirin in the treatment of chronic hepatitis C (1). Both IFN and ribavirin have many side-effects in different parts of the body. Cutaneous side-effects at the injection site and dermatological diseases such as lichen planus (2, 3), vitiligo (4), psoriasis, leukoclastic vasculitis, lupus erythematosus (5, 6) cutaneous sarcoidosis (7), eczematoid drug reaction, and trichomegaly (8) have been reported for IFN alfa therapy. Other IFN-based cutaneous side-effects that have been reported in Turkey include cutaneous necrosis in the injection side (9), vitiligo, and hyperpigmentation (10). We report a case of chronic hepatitis C with pityriasis rosea (PR) that was confirmed by skin biopsy in the third month of pegylated interferon (PEG-IFN) alfa-2b (Pegintron®, Schering Corporation, Whitehouse Station, NJ, USA) and ribavirin (Rebetol®, Schering-Plough Products, Puerto Rico, Puerto Rico) therapy.

Case Report

A 58-year-old man with chronic hepatitis C was referred to Ankara Atatürk Education and Research Hospital in October 2006. He was followed up without treatment for 3 years. In April 2010, elevated liver enzyme and a high level of HCV RNA were detected. PEG-IFN alfa-2b (100 μ g/week) and ribavirin (1000 mg/day) were started. In the third month of this

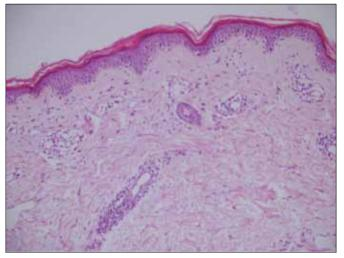

Figure 1. Microscopic appearance of biopsy specimen of skin lesions

treatment, the patient presented with painless skin lesions on his torso that were oval-shaped, salmon pink in colour, and had erythematous borders. The patient had no history of allergies, was not using any other drugs, and had no comorbidities. A skin biopsy was performed and the patient was diagnosed with PR (Figure 1). No therapy was given for PR and PEG-IFN alfa-2b treatment for chronic hepatitis C was maintained. The lesions spontaneously improved within 5 weeks.



Discussion

Pityriasis rosea is an acute inflammatory skin disease and occurs in those aged 15-40 years, especially women, typically in the spring and autumn. The eruption often begins with a single herald patch. Lesions spread rapidly and usually appear on the trunk as a 2-3 cm oval scaly plague with a salmon-coloured area and a darker erythematous peripheral zone. The herald patch is typically followed 1-2 weeks later by the appearance of numerous smaller, oval, erythematous, scaly and slightly pruritic plaques that tend to occur in a 'Christmas tree' pattern on the trunk and resolve spontaneously within 4-8 weeks. The aetiology is unknown but some viral agents have been suspected, such as human herpesvirus-7 (HHV-7) and human herpesvirus-6 (HHV-6) (11, 12). In addition, some drugs have been found to be the cause of a PR-like eruption. Some of these drugs can be followed as barbiturates, bismuth, captopril, clonidine, imatinib, isotretinoin, levamisole, metronidazole, terbinafine, omeprazole, diptheria toxoid, and gold (13).

In the literature, there is only one patient in which PR emerged while they were receiving IFN-alpha 2a for Behcet's disease (14). In that patient, on the fourteenth day of IFN treatment, pruritus and a rash on his trunk emerged and the diagnosis of PR was confirmed by skin biopsy. Also, in the course of chronic hepatitis C virus (HCV) infection dermatological conditions such as mixed cryoglobulinemia, porphyria cutanea tarda, and lichen planus have been demonstrated (15). In a patient positive for HCV antibodies, lichenoid lesions were seen after usage of nimesulide (16). It was speculated that HCV positivity might be the cause of the photolichenoid eruption, and nimesulide might have contributed to that process as a photosensitising NSAID. However, the relationship between PR and hepatitis C infection is unclear and there is no case in the literature of PR emerging during the course of chronic hepatitis C infection or during treatment for HCV infection. Treatment of PR is rarely needed. In some cases caution is needed to avoid the possible activation of PR lesions (17). In a study of the efficacy of acyclovir on PR, it was concluded that acyclovir might be more effective than follow-up without treatment in reducing erythema and shortening the duration of PR (18). In another study, ultraviolet A1 phototherapy was thought to be a useful, well-tolerated treatment choice for patients suffering from PR with extensive eruptions and pruritus (19). In our case, no treatment was needed, and after 5 weeks the lesions healed spontaneously, without any modification of the treatment for chronic hepatitis C infection. In conclusion, IFNs have several cutaneous side-effects. Our case is the first of PR emerging in a patient with chronic hepatitis C infection while receiving PEG-IFN alfa-2b and ribavirin.

Ethics Committee Approval: N/A.

Informed Consent: N/A.

Peer-review: Externally peer-reviewed.

Author contributions: Concept – R.G., S.K.; Design – R.G., S.K., İ.H.; Supervision – R.G., M.T.; Data Collection&/or Processing – S.K., İ.H.; Analysis&/or Interpretation – R.G., S.K., İ.H.; Literature Search – R.G., S.K.; Writing – S.K., İ.H., R.G.; Critical Reviews – R.G., M.T.

Conflict of Interest: No conflict of interest was declared by the authors. **Financial Disclosure:** No financial disclosure was declared by the authors.

References

- Asian Pacific Association for the Study of the Liver (APASL) Hepatitis C Working Party, McCaughan GW, Omata M, Amarapurkar D, Bowden S, Chow WC, et al. Asian Pacific Association for the Study of the Liver consensus statements on the diagnosis, management and treatment of hepatitis C virus infection. J Gastroenterol Hepatol 2007;22:615-33. [CrossRef]
- Dalekos GN, Hatzis J, Tsianos EV. Dermatologic disease during interferon-alpha therapy for chronic viral hepatitis. Ann Intern Med 1998;128:409-10. [CrossRef]
- Dalekos GN, Christodoulou D, Kistis KG, Zervou EK, Hatzis J, Tsianos EV. A prospective evaluation of dermatological side-effects during alpha-interferon therapy for chronic viral hepatitis. Eur J Gastroenterol Hepatol 1998;10:933-9. [CrossRef]
- Simsek H, Savas C, Akkiz H, Telatar H. Interferon-induced vitiligo in a patient with chronic viral hepatitis C infection. Dermatology 1996;193:65-6. [CrossRef]
- Fried MW. Side effects of therapy of hepatitis C and their management. Hepatology 2002;36(Suppl 1):S237-44. [CrossRef]
- Shiffman ML. Side effects of medical therapy for chronic hepatitis
 C. Ann Hepatol 2004;3:5-10.
- 7. Fantini F, Padalino C, Gualdi G, Monari P, Giannetti A. Cutaneous lesions as initial signs of interferon alpha-induced sarcoidosis:report of three new cases and review of the literature. Dermatol Ther 2009;22(Suppl 1):S1-7. [CrossRef]
- Goksugur N, Karabay O. Eyelash and eyebrow trichomegaly induced by interferon-alfa 2a. Clin Exp Dermatol 2007;32:583-4. [CrossRef]
- Guner R, Yapar D, Sarici M, Tasyaran MA. Pegileinterferon alfa-2b enjeksiyonuna bağlı kutanöz nekroz:Olgu sunumu. Viral Hepatit Derg 2010;16:77-9.
- Gurbuz Y, Tutuncu EE, Ozturk DB, Baylak A, Sencan I. Kronik hepatit C tedavisini takiben gelişen cilt bulguları;iki olgu sunumu. Viral Hepatit Derg 2011;17:84-7.
- Drago F, Broccolo F, Rebora A. Pityriasis rosea:an update with a critical appraisal of its possible herpesviral etiology. J Am Acad Dermatol 2009;61:303-18. [CrossRef]
- Canpolat Kirac B, Adisen E, Bozdayi G, Yucel A, Fidan I, Aksakal N, et al. The role of human herpesvirus 6, human herpesvirus 7, Epstein-Barr virus and cytomegalovirus in the aetiology of pityriasis rosea. J Eur Acad Dermatol Venereol 2009;23:16-21. [CrossRef]
- González LM, Allen R, Janniger CK, Schwartz RA. Pityriasis rosea:an important papulosquamous disorder. Int J Dermatol 2005;44:757-64. [CrossRef]
- Durusoy C, Alpsoy E, Yilmaz E. Pityriasis rosea in a patient with Behçet's disease treated with interferon alpha 2A. J Dermatol 1999;26:225-8.
- Berk DR, Mallory SB, Keeffe EB, Ahmed A. Dermatologic disorders associated with chronic hepatitis C:effect of interferon therapy. Clin Gastroenterol Hepatol 2007;5:142-51. [CrossRef]
- Tursen U, Kaya TI, Kokturk A, Dusmez D. Lichenoid photodermatitis associated with nimesulide. Int J Dermatol 2001;40:767-8. [CrossRef]
- 17. Drago F, Rebora A. Treatments for pityriasis rosea. Skin Therapy Lett 2009;14:6-7.
- 18. Rassai S, Feily A, Sina N, Abtahian S. Low dose of acyclovir may be an effective treatment against pityriasis rosea:a random investigator-blind clinical trial on 64 patients. J Eur Acad Dermatol Venereol 2011;25:24-6. [CrossRef]
- Lim SH, Kim SM, Oh BH, Ko JH, Lee YW, Choe YB, et al. Low-dose Ultraviolet A1 Phototheraphy for Treating Pityriasis Rosea. Ann Dermatol 2009;21:230-6. [CrossRef]